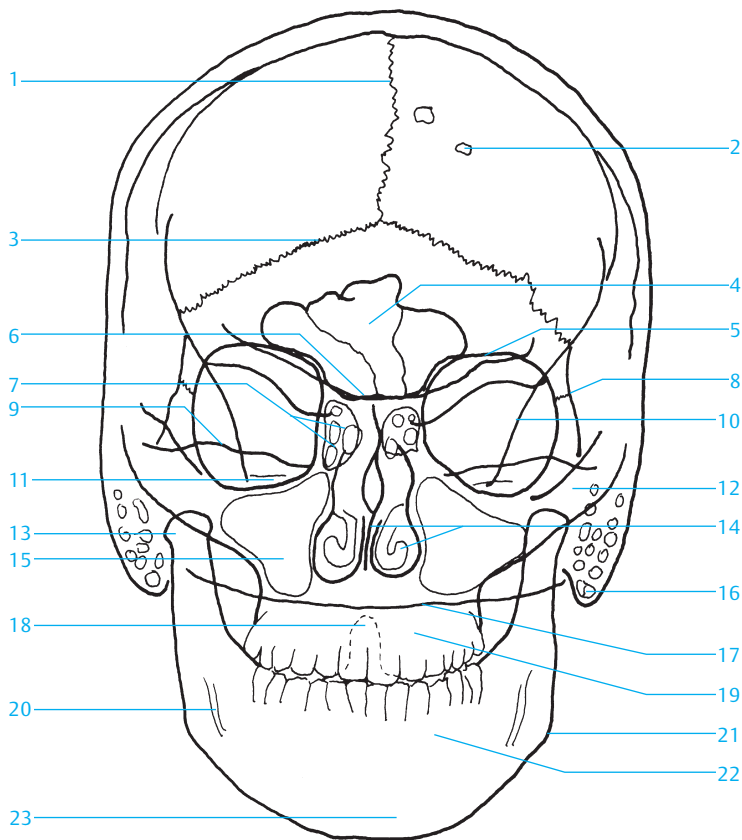
- | | |
|-----------------------------------|---|
| 1 Sagittal suture | 13 Condylar process of the mandible |
| 2 Pacchionian granulations | 14 Nasal septum and inferior nasal bones |
| 3 Lambdoid suture | 15 Maxillary sinus |
| 4 Frontal sinus | 16 Mastoid process |
| 5 Roof of the orbit | 17 Occiput |
| 6 Sphenoid | 18 Dens of the axis |
| 7 Ethmoid sinus | 19 Maxilla |
| 8 Frontozygomatic suture | 20 Mandibular canal |
| 9 Petrous ridge | 21 Angle of the mandible |
| 10 Innominate line | 22 Mandible |
| 11 Internal auditory canal | 23 Mental protuberance |
| 12 Zygomatic arch | |





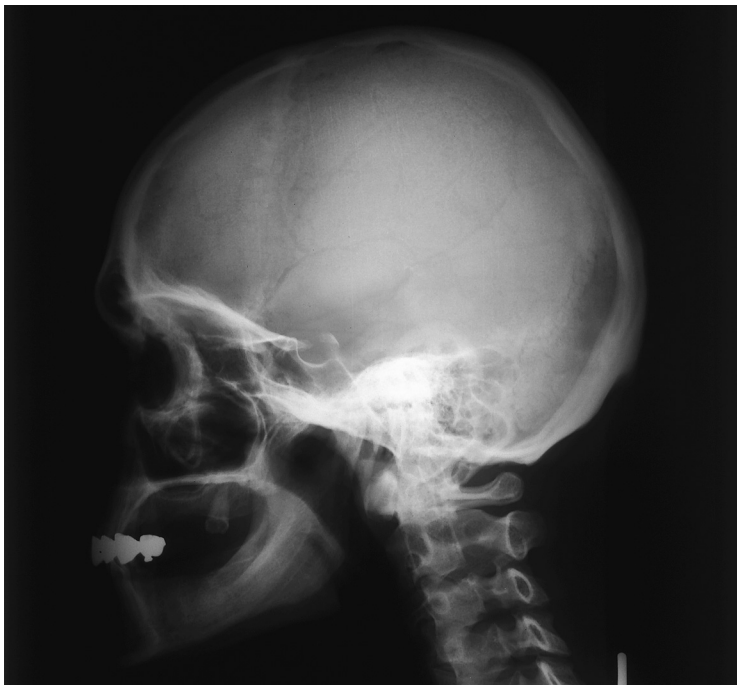

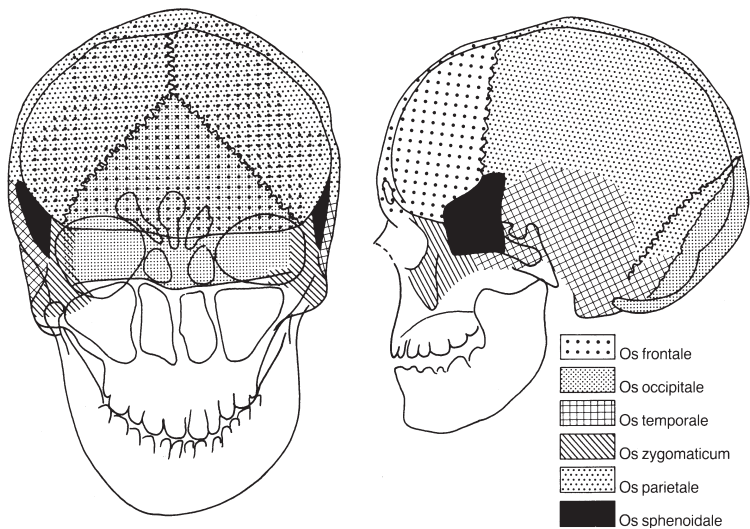

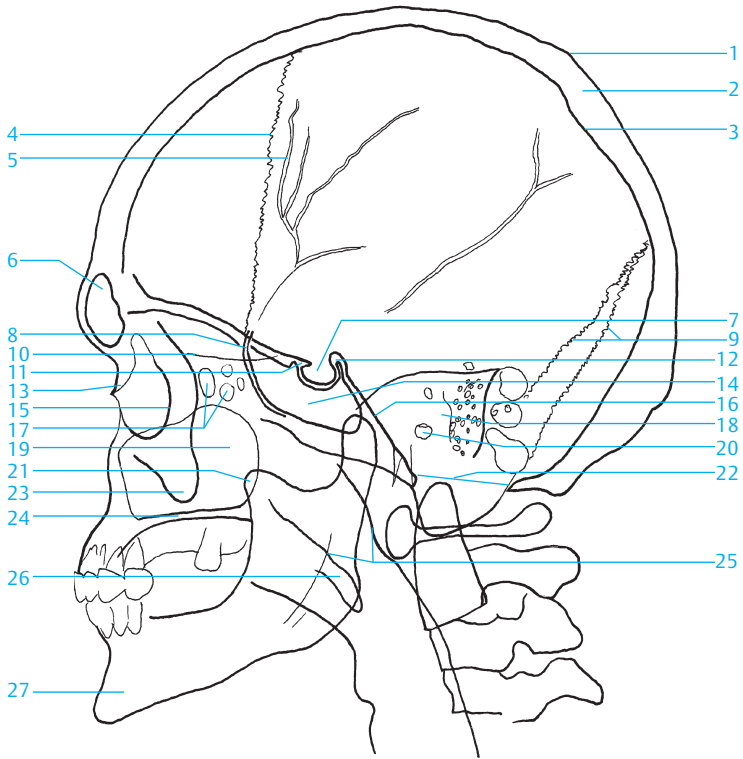

- | | |
|--|--|
| 1 Outer table of the parietal bone | 16 Clivus |
| 2 Diploe | 17 Ethmoid sinus |
| 3 Inner table of the parietal bone | 18 Petrous portion of the temporal bone |
| 4 Coronal suture | 19 Maxillary sinus |
| 5 Groove of the middle meningeal artery | 20 Opening of the external auditory canal |
| 6 Frontal sinus | 21 Coronoid process of the mandible |
| 7 Pituitary fossa | 22 Foramen magnum |
| 8 Greater wing of the sphenoid | 23 Zygomatic process |
| 9 Lambdoid suture | 24 Hard palate |
| 10 Cribriform plate | 25 Nasopharynx |
| 11 Anterior clinoid process | 26 Soft palate |
| 12 Posterior clinoid process | 27 Mandible |
| 13 Nasal bone | |
| 14 Sphenoid sinus | |
| 15 Zygomatic bone (lateral wall of the orbit) | |





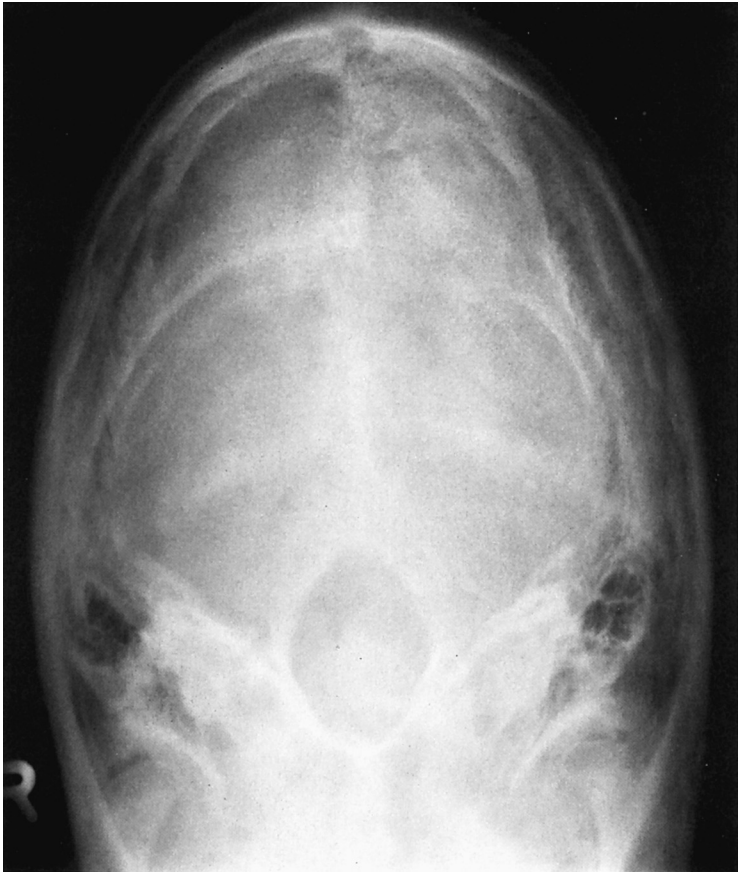

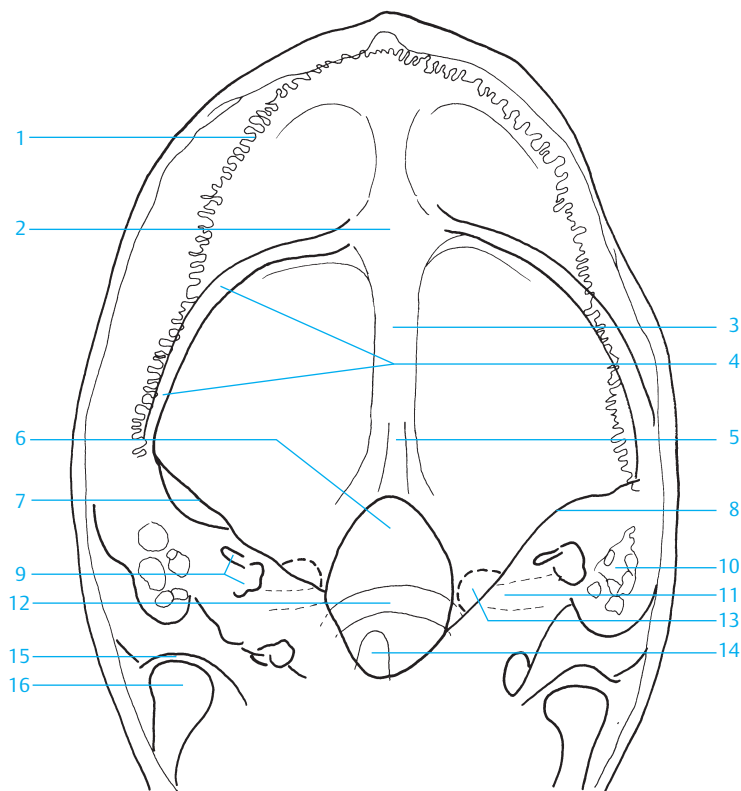

- | | |
|--|---------------------------------------|
| 1 Lambdoid suture | 9 Semicircular canals |
| 2 Occipital protuberances (external and internal) | 10 Mastoid air cells |
| 3 Occipital bone | 11 Internal auditory canal |
| 4 Sulcus of the transverse sinus | 12 Posterior arch of the atlas |
| 5 Occipital crest | 13 Jugular foramen |
| 6 Foramen magnum | 14 Dens |
| 7 Petrous bone | 15 Temporomandibular joint |
| 8 Arcuate eminence | 16 Condyle of the mandible |





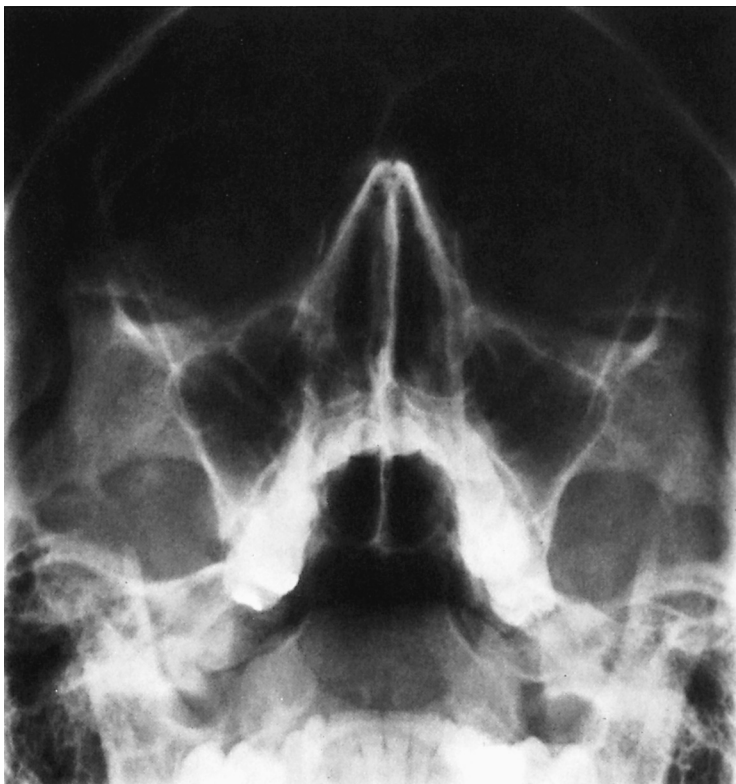

- | | |
|---------------------------------------|---|
| 1 Frontal sinus | 11 Maxillary sinus |
| 2 Nasal bone | 12 Alveolar recess of the maxilla |
| 3 Anterior ethmoid sinus | 13 Sphenoid sinus |
| 4 Orbit | 14 Foramen ovale |
| 5 Nasal septum | 15 Alveolar process of the maxilla |
| 6 Greater wing of the sphenoid | 16 Condyle of the mandible |
| 7 Infraorbital foramen | 17 Petrous ridge |
| 8 Foramen rotundum | 18 Tongue |
| 9 Posterior ethmoid sinus | 19 Mandible |
| 10 Zygomatic bone | |